

# Part 1 Top 10 Infectious Aquatic Diseases





Some 11.5 million households in the U.S. own pet fish (that's more than own birds or horses!).



Yet, <u>aquatic veterinarians</u> a make up only around 0.2% of the total veterinarians in the U.S.

# 1. Columnaris disease

#### Classic case:

- "Saddleback" lesions are patches of pale discoloration of skin +/- red edges located dorsally (at the base of and around the dorsal fin)
- Gills may have patchy white or tan discolored areas (i.e., "necrosis")
- These and other affected areas of fish may have increased mucus/slimy exudate
- Fin deterioration
- Anorexia, oral mucosal erosion and/or ulceration
- o Dx: Etiology: Flavobacterium columnare is a gram-negative, rod-shaped, long and motile filamentous bacterium
  - Dx: see "waving haystacks" of bacteria on wet mount slides of lesions from skin, fin, or gills
    - Although this is considered "classic," these are not always evident on wet mount evaluation

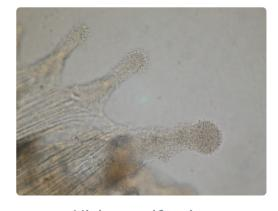

High magnification photomicrograph of a fin biopsy showing a clump of Flavobacterium columnare bacteria – note the commonly seen "haystack" formations on the edges of fin rays

## Tx:

- Early infection/bath treatment: add potassium permanganate, hydrogen peroxide, or diquat to the water
- Chronic disease: bath treatment as above but may also need to treat with medicated feed containing florfenicol or oxytetracycline
- Prevent: minimize traumatic injuries, reduce organic debris in the tank, including uneaten feed

# Pearls:

- Environmental or handling factors often compromise skin/mucus and predispose to columnaris infection
- Can spread rapidly
- Uneaten food may serve as a reservoir
- There is a <u>columnaris vaccine</u> in the U.S. for largemouth bass and channel catfish

# 2. Motile aeromonad septicemia

# Classic case:

Variable morbidity and mortality rates (depend on water quality, dissolved oxygen level, stress level)

- External hemorrhages, petechiae, and/or erythema; can have ulceration
- Hemorrhages/petechiae in the viscera, body wall, and peritoneum
- Other non-specific signs may be present, including ascites

# o Dx:

- Etiology: most often caused by motile Aeromonas spp. infection in freshwater fish (Vibrio spp. are more common cause in marine fish)
  - Often "secondary" to poor management or husbandry issues
  - Dx: bacterial culture of kidney, brain, other affected organs

Motile aeromonad septicemia in a fish

# ∘ Tx:

- Correct underlying stressors including environmental or other management issues
- Antibiotics, based on culture and susceptibility

# • Pearls:

- Risk factors include poor water quality (including low dissolved oxygen levels, elevated ammonia), trauma,
   and handling stress
- "Red sore disease" is a common manifestation of this seen in wild game fish
  - Combination of motile *Aeromonas* sp. infection and protist parasite infection (often *Epistylis* or *Heteropolaria* both sessile ciliates)

# 3. "Ich" (freshwater) or "white spot disease" (freshwater or marine)

#### Classic case:

- Small white spots all over fish (body, gills, fins)
- Extreme lethargy, inappetance, mortality

#### o Dx:

- Freshwater etiology: *Ichthyophthirius multifiliis* ("Ich") is a ciliated obligate parasitic protozoa that can reproduce exponentially (hundreds to a thousand offspring in one life cycle)
- Marine etiology: *Cryptocaryon irritans* has a similar "explosive" numberstype life cycle



Ich in a freshwater fish; note the white spots all over the surface

- Dx: microscopic evaluation of skin, fin, and/or gill scrape or biopsy -- make a slide to see characteristic ciliated protozoa with gray/granular interior that rotates slowly or moves like an amoeba
  - This life stage, known as the feeding stage or "trophont," is often embedded under skin or mucus (when seen in tissue biopsies)
  - For mature freshwater *Ichthyophthirius* stages, horseshoe-shaped macronucleus is more apparent
  - For marine *Cryptocaryon*, internal structures are not easily seen in any stages.
- **Tx:** only free-swimming, infective stages ("theronts") in the water for both freshwater Ichthyophthirius and marine Cryptocaryon are susceptible to treatment!
  - Pet fish: multiple treatments of formalin or malachite green (the latter cannot be dispensed by vet but may be available over-the-counter)
    - Alternatively, for many freshwater species, 4-5 g/L salt for an extended period of time, depending on temperature
  - Copper therapy
  - Refractory to treatment: parasites encysted in the environment and those on the fish

# • Pearls:

- Life cycle varies depending on temperature at "warmer" temperatures (78–80°F [25.5–26.6°C]), freshwater *Ichthyophthirius* treatment period may last a week or more
- For *Cryptocaryon* in marine tropical fish, treatment duration may be 4–6 weeks because the life cycle of *Cryptocaryon* is significantly longer than that of freshwater *Ichthyophthirius*
- Recovered fish can be silent shedders (carriers) in the future and will have some degree of immunity
- The classic white spot of "Ich" seen grossly is actually the encysted parasite surrounded by tissue reaction by the fish

■ In younger stages of freshwater *Ichthyophthirius*, the "U" or "C" shaped macronucleus may not be apparent

# 4. Velvet disease (freshwater and marine)

#### Classic case:

- Swimming against objects or substrate (flashing), lethargy, gathering near the surface more than usual
- Affected fish have a dusty, velvet appearance, but this may not be readily apparent in lighter colored fish or in predominantly gill infestations

## o Dx:

■ Etiology: Amyloodinium ocellatum is a parasitic dinoflagellate that attaches to, and invades, the skin of brackish to marine fish (salinity of 3–45 ppt)



Velvet disease in a fish

- Etiology: Piscinoodinium pillulare (and several others) are freshwater counterparts to Amyloodinium, and are very similar in appearance microscopically
  - Both marine and freshwater parasites can have explosive population growth in one life cycle i.e., one adult may lead to hundreds of organisms in one generation
- Dx: wet mount preparation of gill tissue shows many small pale brown/golden organisms (trophonts)
  - Microscopic exam: round, ovoid, or pear-shaped, brown/golden trophonts (feeding stages) are evident anchored to the gill epithelium, fins, and skin

#### o Tx:

- Rx for pet fish can include use of a chloroquine extended bath
- Extended Rx of copper sulfate is one of the few legal options for food animals, but can also be used in marine pet fish and in freshwater (in many instances)
- A pH-adjusted freshwater dip (0 ppt, for 3–5 minutes) will help remove significant portions of the brackish to marine Amyloodinium "feeding" or trophont stage
  - Some euryhaline species (those that have a wide salinity tolerance) can handle extended freshwater exposure for 2–3 weeks
- A saltwater dip (30 ppt for 3–5 minutes) will help remove the freshwater parasite in freshwater species
- Note: extended treatments which include the environment are required due to more resistant environment life stages found off the fish in both freshwater and marine infections

#### Pearls:

- The feeding stage (trophont) of *Amyloodinium* is non-flagellated, nonmotile, and pigmented while the infective stage (dinospore) is motile
- Tomonts (the reproductive stage found off the fish and in the environment) are more resistant to treatment

# 5. Lymphocystis

# Classic case:

■ Papillomatous or pebble-like masses (or "warts") on the fins, gills, or skin

#### o Dx

- Etiology: infection with an iridovirus known as *Lymphocystivirus* or Lymphocystis disease virus (LCDV), a member of the family Iridoviridae
- Dx: microscopic evaluation of the masses reveals enlarged fibroblasts (they become "virus-making factories") which look like "balloons"

# Tx:

- None, self-limiting in days to weeks if infection is not too severe (up to 6 weeks)
- Isolation of grossly/visibly infected specimens may help reduce viral loading and spread in the system
- Supportive care (e.g., increased or decreased salinity to aid in osmoregulation, antibiotics if secondary infections seen) may be warranted if severe infection

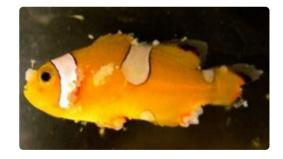

clownfish with severe
lymphocystis disease caused by
Lymphocystivirus; note
nodules/wart-like lesions on fins,
head, and body and the erosion
and ulceration on the body

#### Pearls:

- Mainly of aesthetic concern in "light cases"
- If significant portions of the skin or gills are affected (i.e., in moderate to more severe cases), mortalities may result from impaired osmoregulation, secondary bacterial infections, and other opportunistic diseases
- Because fibroblasts are a common cell type found in multiple organ systems, internal organs may also be affected with lesions only apparent at necropsy
- Does not affect cyprinids (e.g., koi and goldfish), catfish, or salmonids
- Contagious, but more likely if there are skin wounds/trauma or other significant stressors

# 6. Bonus! 6. Head and lateral line erosion (HLLE) disease/syndrome

- Classic case: a.k.a. "Hole in the head disease"
  - Seen in freshwater (especially in cichlids) and ornamental marine species (especially in surgeonfishes, tangs, and angelfishes)
  - Erosions around eyes/on the head and along the lateral line

#### o Dx:

- Etiology: considered to be a syndrome, use of activated carbon has been proven as one cause in published marine studies
- Other etiologies and/or predisposing factors that are suspected but as yet unproven include nutrition, water quality, high oxidation/reduction potential (ORP), and/or infectious agents (e.g., internal parasites such as flagellates)

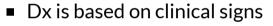

#### ∘ Tx:

- Improve water quality, remove activated carbon filters, address any stray voltage near tank, enhance diet/ micronutrients (including vitamins and antioxidants)
- Metronidazole if flagellate infestation is suspected or diagnosed: administer in feed or add to water
- Pearls: common!
  - Underlying causes are as yet to be determined; marine and freshwater etiologies may differ
  - The lateral line is part of the nervous system and helps fish navigate: helps to detect movement, vibration, and pressure differences in the water
  - Click here to see a <u>diagram of the lateral line</u> sensory organ with neuromasts
  - Fish with advanced HLLE may have irreparable scarring of skin tissue

Images courtesy of <u>Liz WinfreyV</u> (fish tank), Roy Yanong (clownfish, columnaris, head and lateral line disease, lymphocystis, HLLE), <u>Sneha srivatsa</u> (hemorrhagic septicemia), <u>djpalme</u> (ich), <u>mydigitallife</u> (velvet infection), <u>Nick Hobgood</u> (lymphocystis).

**Exotics** 

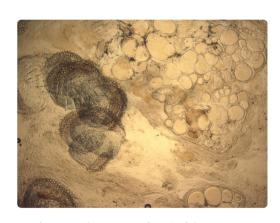

Photomicrograph of skin scrape
(wet mount) from a clownfish with
lymphocystis disease; note round
to ovoid /balloon-shaped
structures to the right of the
scales - these are greatly enlarged
fibroblasts filled with viral
particles



Head and lateral line erosion in a Pacific blue tang